YCELLBIO-KIT

HEMATOLOGY REPORT

4

Patient Name : _____ **Collect Date :** _____
Patient Number : _____ **Operator :** ABX **Department :** _____
Seq.# : 7 **Sample ID :** SAMPLE PRP **Physician :** _____
Birthdate : _____ **Age :** _____ **Gender :** _____ **Running Date :** 10/25/2012 12:42:30 PM **Blood Type :** Standard
Comment : _____

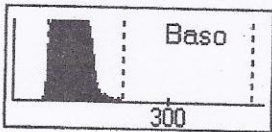

WBC	10.4	h	10 ⁹ /mm ³
	%		#
LYM	81.0	!	8.46 !H
MON	9.5	!	0.99 !
NEU	8.5	!	0.89 !L
EOS	0.4	!	0.04 !
BAS	0.6		0.06



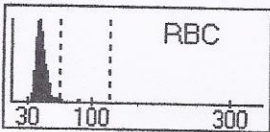

RBC	0.05	*L	10 ⁹ /mm ³
HGB	0.1	L	g/dl
HCT	0.0	*L	%
MCV	0	*L	µm ³
MCH	0.0	*L	pg
MCHC	0.0	*L	g/dl
RDW	-----		%

Suspected Pathology
 LEUKO : lymphocytosis, neutropenia, nrbc's
 ERYTHRO : rbc interpretation impossible
 THROMBO : thrombocytosis



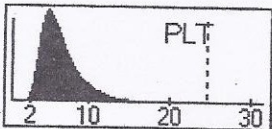

PLT	1344	H	10 ³ /mm ³
MPV	6.7		µm ³

Morphology Flags
 leuko : LL, NL
 erythro : MIC

Analyzer Alarms

Microscopic Examination

	+	++	+++				
Anisocytosis	<input type="checkbox"/>	<input type="checkbox"/>	<input type="checkbox"/>	Neutrophils	_____	Metamyelocytes	_____
Hypochromia	<input type="checkbox"/>	<input type="checkbox"/>	<input type="checkbox"/>	Band Cells	_____	Myelocytes	_____
Polychromasia	<input type="checkbox"/>	<input type="checkbox"/>	<input type="checkbox"/>	Lymphocytes	_____	Promyelocytes	_____
Poikilocytosis	<input type="checkbox"/>	<input type="checkbox"/>	<input type="checkbox"/>	Monocytes	_____	Blasts	_____
Microcytosis	<input type="checkbox"/>	<input type="checkbox"/>	<input type="checkbox"/>	Eosinophils	_____	Atypical	_____
Macrocytosis	<input type="checkbox"/>	<input type="checkbox"/>	<input type="checkbox"/>	Basophils	_____	NRBC's	_____
Plts Aggregates	<input type="checkbox"/>	<input type="checkbox"/>	<input type="checkbox"/>	Comment :	_____		

YCELLBIO-KIT

HEMATOLOGY REPORT

4

Patient Name : _____ **Collect Date :** _____
Patient Number : _____ **Operator :** ABX **Department :** _____
Seq.# : 6 **Sample ID :** SAMPLE 1WB **Physician :** _____
Birthdate : _____ **Age :** _____ **Gender :** _____ **Running Date :** 10/25/2012 12:40:59 PM **Blood Type :** Standard
Comment : _____

WBC	4.0	/	10 ³ /mm ³
	%		#
LYM	34.9		1.38
MON	5.8		0.23
NEU	56.6		2.25
EOS	2.4		0.10
BAS	0.3		0.01



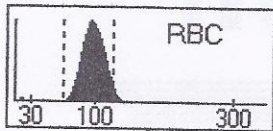

RBC	4.80	10 ⁶ /mm ³
HGB	15.0	g/dl
HCT	44.2	%
MCV	92	µm ³
MCH	31.2	pg
MCHC	33.8	g/dl
RDW	12.3	%
PLT	200	10 ³ /mm ³
MPV	6.8	µm ³

Suspected Pathology



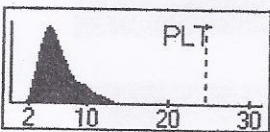

Morphology Flags

Analyzer Alarms

Microscopic Examination

	+	++	+++				
Anisocytosis	<input type="checkbox"/>	<input type="checkbox"/>	<input type="checkbox"/>	Neutrophils	_____	Metamyelocytes	_____
Hypochromia	<input type="checkbox"/>	<input type="checkbox"/>	<input type="checkbox"/>	Band Cells	_____	Myelocytes	_____
Polychromasia	<input type="checkbox"/>	<input type="checkbox"/>	<input type="checkbox"/>	Lymphocytes	_____	Promyelocytes	_____
Poikilocytosis	<input type="checkbox"/>	<input type="checkbox"/>	<input type="checkbox"/>	Monocytes	_____	Blasts	_____
Microcytosis	<input type="checkbox"/>	<input type="checkbox"/>	<input type="checkbox"/>	Eosinophils	_____	Atypical	_____
Macrocytosis	<input type="checkbox"/>	<input type="checkbox"/>	<input type="checkbox"/>	Basophils	_____	NRBC's	_____
Plts Aggregates	<input type="checkbox"/>	<input type="checkbox"/>	<input type="checkbox"/>	Comment :	_____		
